# An Autosomal Recessive Form of Spastic Cerebral Palsy (CP) With Microcephaly and Mental Retardation

Anna Rajab,<sup>1,2</sup> Seung-Yun Yoo,<sup>4,5</sup> Aiman Abdulgalil,<sup>3</sup> Salem Kathiri,<sup>2</sup> Riaz Ahmed,<sup>2</sup> Ganeshwaran H. Mochida,<sup>4,5,6</sup> Adria Bodell,<sup>4,5</sup> A. James Barkovich,<sup>7</sup> and Christopher A. Walsh<sup>4,5</sup>\*

<sup>1</sup>Genetic Unit, DGHA, Ministry of Health, Muscat, Sultanate of Oman
<sup>2</sup>Department of Pediatrics, Royal Hospital, Muscat, Sultanate of Oman
<sup>3</sup>Pediatric Unit, Rustaq Regional Hospital, Rustaq, Sultanate of Oman
<sup>4</sup>Department of Neurology and Howard Hughes Medical Institute,
Beth Israel Deaconess Medical Center and Harvard Medical School, Boston, Massachusetts
<sup>5</sup>Division of Genetics, Children's Hospital Boston, Boston, Massachusetts
<sup>6</sup>Pediatric Neurology Unit, Department of Neurology, Massachusetts General Hospital, Boston, Massachusetts
<sup>7</sup>Department of Radiology, University of California San Francisco, San Francisco, California

Received 29 July 2005; Accepted 29 March 2006

Cerebral palsy (CP) is defined as any nonprogressive motor deficits resulting from cerebral abnormalities that occur in the prenatal or perinatal period. Symptoms become apparent during the first year of life. Genetic forms of CP account for about 2% in European populations but are thought to cause a substantial proportion in consanguineous families. We have identified a large consanguineous family from Oman with spastic diplegia, microcephaly, and mental retardation. Additional manifestations include hyperreflexia, clumsiness,

unstable gait, drooling, and dysarthria. There was phenotypic variability among different individuals, but spastic diplegia, microcephaly, and mental retardation were three constant traits present in all affected individuals.

© 2006 Wiley-Liss, Inc.

**Key words:** spastic diplegia; microcephaly; mental retardation; autosomal recessive inheritance

How to cite this article: Rajab A, Yoo S-Y, Abdulgalil A, Kathiri S, Ahmed R, Mochida GH, Bodell A, Barkovich AJ, Walsh CA. 2006. An autosomal recessive form of spastic cerebral palsy (CP) with microcephaly and mental retardation. Am J Med Genet Part A 140A:1504–1510.

# INTRODUCTION

Cerebral palsy (CP) is a large group of disorders impairing control of movement due to a defect or lesion of the developing brain. Symptoms become apparent within the first few years of life and generally do not worsen over time [Hughes and Newton, 1992]. It is a common disorder of childhood, with an incidence of 1 in 250–1,000 births [Pharoah et al., 1987; Bundey and Alam, 1993]. Individuals with CP may have difficulty in fine motor skills, maintaining balance and walking, or have involuntary movements such as uncontrollable writhing motions of the hands or drooling. Some patients may also have mental retardation and seizures, and some children with CP are born with an abnormally small head (microcephaly) [NINDS, 2005].

CP is divided into four main categories: spastic, athetoid, ataxic, and mixed forms, according to the type of movement disturbance [Hughes and Newton, 1992; NINDS, 2005]. Spastic CP accounts for approxi-

mately 70–80% of cases, and is subdivided into hemiplegic, diplegic, quadriplegic, and monoplegic types, depending on which limbs are affected. Spastic CP patients show increased deep tendon reflexes, hypertonia, and weakness. Scissors gait is common. The most severe form of spastic CP, spastic quadriplegia is frequently accompanied by dysarthria. Athetoid and ataxic CP comprise 10–20% and 5–10% of cases, respectively. The most common mixed forms are spasticity and athetoid movements, but other combinations are also possible [NINDS, 2005].

Anna Rajab and Seung-Yun Yoo contributed equally to this work. Grant sponsor: National Alliance for Autism Research (NAAR); Grant sponsor: NINDS; Grant number: 2R37NS35129.

\*Correspondence to: Christopher A. Walsh, 77 Avenue Louis Pasteur, NRB Room 266, Boston, MA 02115. E-mail: cwalsh@bidmc.harvard.edu DOI 10.1002/ajmg.a.31288



The cause of CP is often hard to determine but about 10–15% of cases appear to be due to intrapartum problems [Blair and Stanley, 1988]. The other major risk factors are prematurity, small size for gestational age, and multiple births [Stanley, 1994]. Inherited factors are thought to contribute to approximately 2% of cases in European populations [Hughes and Newton, 1992; Mitchell and Bundey, 1997]; however, with increased understanding of genetic patterns that cause neonatal brain disorders, it is clear that de novo mutations and recessive disorders can often simulate "nongenetic" conditions. A study of CP prevalence in Asian (almost exclusively from Northern Pakistan) and non-Asian populations in Yorkshire, United Kingdom has reported a twofold increase in CP prevalence in the Asian population (6.42 cases per 1,000) compared to non-Asian population (3.18 cases per 1,000) [Sinha et al., 1997]. Since about 60% of the Asian families in this study had a known history of consanguineous marriages, and since about a third of the affected children in these families had a first or second degree relative with the same type of CP, recessive genes may have caused the increased incidence. An independent study from Saudi Arabia reported a 2.5-fold increase in the occurrence of CP in consanguineous families [Al-Rajeh et al., 1991], also strongly suggesting that the recessive forms of CP

A genetic form of spastic CP with microcephaly and mental retardation has previously been described in the literature [Adler, 1961; Bundey and Griffiths, 1977; Gustavson et al., 1989; Mitchell and Bundey, 1997]. All patients were born to healthy consanguineous parents and have affected sibling(s). Autosomal recessive inheritance was predicted in most cases; however, no causative gene has been identified.

Here we report on a detailed clinical description of a large consanguineous family from Oman showing spastic CP with microcephaly and mental retardation. Our analysis provides evidence that a heritable factor causes these symptoms in this family, and reiterates the importance of recessive genes as a cause of CP.

## PATIENTS AND METHODS

## **Clinical Studies**

We examined a large consanguineous family from the Sultanate of Oman. Ten relatives exhibited spastic diplegia, microcephaly, and mental retardation. Forty-four members of the family were examined independently by A.R. and G.H.M., and the imaging studies were reviewed independently by A.J.B. and C.A.W.

## **RESULTS**

The pedigree is shown in Figure 1. The parents are of Omani origin. The extensive consanguinity and the involvement of children of both sexes strongly suggest autosomal recessive inheritance. All patients were born at term after a normal pregnancy. None had a history of asphyxia, hypoglycemia, or other perinatal complications. In general, patients were hypotonic as infants. They showed delayed psychomotor and speech development. The clinical findings are summarized in Tables I and II.

## **Example Case Histories**

Here we describe three affected siblings (Patient 1, 2, and 3) in detail as representative cases followed by a summary of rest of the patients.

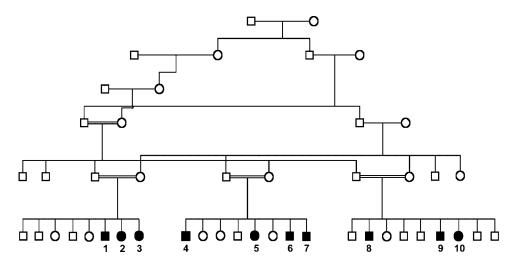

 $F_{1G}$ . 1. Pedigree structure of the family. There is a high frequency of consanguineous marriage in this family. Patients described in this study are numbered. Squares and circles indicate males and females, respectively. Affected individuals are shown as filled symbols. The parents of patients are not listed on the order of birth for the sake of viewing.

1506 RAJAB ET AL.

TABLE I. Common Craniofacial and Neurological Manifestations

Common craniofacial findings	Common neurological traits
Postnatal microcephaly	Nonprogressive spasticity in lower limbs
Brachycephaly	Clumsiness
Low anterior and temporal hairlines	Tremulous hand movements
Mild sloping of forehead	Unsteady gait
Simple ears	Delayed developmental milestones Dysarthria

All 10 patients exhibited these symptoms. Severity of each symptom varied among different individuals.

## Patient 1

The propositus is a 16-year-old young man who was born at full term after an uncomplicated pregnancy via a normal spontaneous vertex delivery. There were no perinatal complications. He is the sixth of eight siblings and has two similarly affected sisters and five healthy siblings (Fig. 1). The occipito-frontal circumference (OFC), length, and weight at birth were 33 cm (9th centile), 47 cm (13th centile), and 2.85 kg (12th centile), respectively. He was hypotonic as an infant and showed a delay in acquiring developmental milestones. He crawled at age 2 and started to walk at age 3. His speech was significantly delayed. There were no hospitalizations or major illnesses during childhood.

Examination at the age of 16 showed a teenager with mental retardation, severe microcephaly, and abnormal craniofacial features including low frontal and temporal hairlines and simple ears. His height was 140 cm (-4.66 SD), weight 27 kg (-4.04 SD), and OFC 45 cm (-6.67 SD). He showed drooling, dysarthria, and hand movements that were clumsy and dysmetric. He exhibited exaggerated deep tendon reflexes and increased tone in all four limbs; however, the lower limbs were more severely affected than the upper ones. He was unable to run fast and tended to fall with fast walking or turning. There were no joint contractures. Hearing, vision, and cardiac examinations were normal. Abdominal ultrasonographs and skeletal radiographs were normal. Results of laboratory tests, including hematological parameters, serum biochemical parameters, thyroid hormone, serum amino acids, urinary organic acids, and chromosomal analysis, were normal. Brain MRI showed no structural anomalies other than microcephaly.

## Patient 2

Patient 2 is the younger sister of Patient 1 and was born at full term with OFC, length, and weight of 34 cm (32nd centile), 48 cm (33rd centile), and 2.5 kg (4th centile), respectively. She was hypotonic and showed continuous tremors on the right side of the body. Developmental milestones were delayed. At

6 months, she experienced a febrile seizure, after which she continued to experience a febrile generalized tonic-clonic seizures that were controlled with sodium valproate. She started to walk around the age of 6 with the help of physical therapy.

At the age of 15, she was a small teenager with craniofacial abnormalities similar to those of Patient 1. Her OFC, height, and weight were 48 cm, (-3.25 SD), 141 cm (-3.08 SD), and 40 kg (-1.68 SD), respectively. She had severe mental retardation. Her eye movements were slow, but vision was normal. There were no fundoscopic abnormalities. She also showed drooling and dysarthria. She had tremulous hand movements, more pronounced on the right side than on the left. Neurological examination showed bilateral pyramidal signs with increased deep tendon reflexes, brisker on the right side. Her gait was clumsy and unsteady. There was nonprogressive spasticity of the lower limbs. An EEG showed sharp discharges from the temporal regions bilaterally. Abdominal ultrasonographs and skeletal radiographs were normal. Results of laboratory tests, including hematological parameters, serum biochemical parameters, thyroid hormone, serum amino acids, urinary organic acids, and chromosomal analysis, were normal.

#### Patient 3

This patient is the younger sister of Patient 1 and 2. She was born at full term by a normal spontaneous vertex delivery. There were no perinatal complications. Measurements at birth showed OFC of 33 cm (13th centile), length of 49 cm (43rd centile), and weight of 2.5 kg (7th centile). The mother noted the absence of head control at the age of 5 months. Examination at 6 months showed OFC of 37 cm (-4.36 SD), length of 65 cm (36th centile), and weight of 6 kg (8th centile).

At the age of 11, her craniofacial features were similar to those of Patient 1 and 2. Her OFC, height, and weight were 46 cm (-4.3 SD), 115 cm (-4.29 SD), and 15 kg (-3.5 SD), respectively. She has mental retardation, but her social development and bonding skills were satisfactory. She was dysarthric, and her speech was limited to single words indicating simple needs. There were exaggerated deep tendon reflexes and increased tone in all limbs. Abdominal ultrasonographs and skeletal radiographs were normal. Results of laboratory tests, including hematological parameters, serum biochemical parameters, thyroid hormone, serum amino acids, urinary organic acids, and chromosomal analysis, were normal. MRI was normal other than microcephaly (Fig. 2E), and EEG was unremarkable.

#### **Other Patients**

Other patients that are not described here were similar to Patient 1, 2, and 3 (Tables I and II). They

TABLE II. Variable Neurological Manifestations

	Additional features		The right side showed more	severe spasucity man me left	No drooling	Fell from the roof of the	house at the age of $7$ ,	became a wheelchair-	bound, and lost vision on	nie ieit eye		Kyphoscoliosis	Mild intention tremor	Mild intention tremor	Experienced febrile seizures	at the age of 2 for 9 days	Dut no seizures alterwards	Fell from the 1991 of the house at the 1995 of 3, no	bladder or bowel control	
	Scissors gait	Y	Y		Υ	N/A					Y	Z	Z	Y	Y		Þ	-		
	Seizures	Z	$\Lambda_a$		Z	$\lambda_a$					Z	Z	$\lambda_a$	Z	Y		Z	N,		
	Joint contractures in lower limbs	Z	Z		Z	Y					Z	Z	Z	Y	Z		٥	ī		
	Extensor plantar response	Z	Y		Z	Y					Z	Z	Z	Y	Z		٥	1		
	Ankle clonus	Z	Z		Z	Y					Y	Z	Y	Y	Y		Þ	-		
Increased tone	Lower	Y	Y		Y	Υ					Y	Y	Y	Y	Y		PΛ	-		
	Upper limbs	Y	Z		$ m A_{p}$	Υ					Y	Y	Z	Z	Z		PΛ	1		
Brisk deep tendon reflexes	Lower limbs	Y	Y		Y	$ m A_c$					Y	Y	Y	Y	Y		Þ	-		
	Upper limbs	Y	Z		Y	$ m A_c$					Y	Y	Y	Y	Z		Þ	-		
	Current age	16	15		11	21					12	_	4	28	17		71	0.1		
	Patient number	1	2		3	4					v	9	7	&	6		9	70		

Y, Yes; N, No; N/A, not applicable.

Seizures started as febrile seizures and developed into generalized tonic-donic seizures.

Mild.

Skight side is more affected than the left.

Left side is more affected than the right.

1508

RAJAB ET AL.

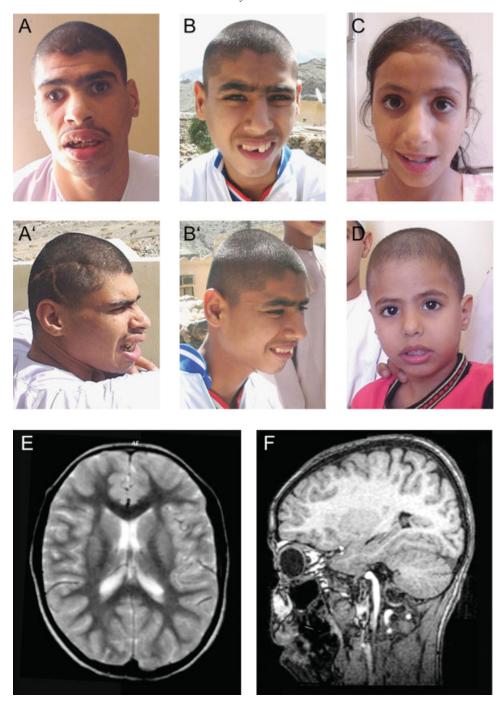

 $F_{1G}$ . 2. Craniofacial morphologies and MRI of the patients with spastic CP. Craniofacial morphologies of Patient 4 ( $\mathbf{A}$  and  $\mathbf{A}'$ ), 9 ( $\mathbf{B}$  and  $\mathbf{B}'$ ), 5 ( $\mathbf{C}$ ), and 6 ( $\mathbf{D}$ ) showing microcephaly, brachycephaly, and low anterior and temporal hairlines. ( $\mathbf{E}$ ) Brain MRI of Patient 3. Conventional spin-echo MR imaging of the brain was performed in multiple planes. This T2-weighted axial image demonstrates the presence of a normal gyral pattern, normal white matter signal, normal basal ganglia, and normal ventricular morphology and size. ( $\mathbf{F}$ ) Brain MRI of Patient 5. Conventional spin-echo MR imaging of the brain was performed in multiple planes. This T1-weighted parasagittal image demonstrates a craniofacial disproportion suggestive of microcephaly. No other abnormalities of brain anatomy are seen.

were born at full term after uncomplicated pregnancies without perinatal complications. Symptoms became noticeable around 6 months of age. All were born with a normal head size, but OFC dropped below the 3rd centile during the first 6 months after birth. The affected individuals also had brachyce-

phaly and low anterior and temporal hairlines (Fig. 2A–D). Brain MRI of Patient 5 showed microcephaly with no other structural abnormalities similar to Patient 3 (Fig. 2F). Mental retardation was apparent. Patients 4 and 10 had fallen from the roof of the house when they were 7 and 3 years old,

respectively. Patient 10 recovered from the injury, but Patient 4 became wheelchair-bound, lost vision in the left eye, and developed seizures. Three patients (Patients 2, 4, and 7) experienced prolonged febrile seizures during their early childhood and later developed epilepsy. All patients were shorter and lighter compared to unaffected siblings.

## **DISCUSSION**

The consanguineous family we described shows an apparent genetic form of spastic CP with microcephaly and mental retardation. The inheritance of this syndrome in this family fits well with an autosomal recessive trait: parents were consanguineous and normal, and children of both sexes were affected in each sibship. Symmetrical spastic diplegia with brisk tendon reflexes were unifying features but differed in severity and were asymmetric in one patient (Patient 2) (Table II). Symmetry of neurological signs is frequently observed in familial cases of spastic CP-like syndromes [Yannet, 1949; Böök, 1953; Mitchell and Bundey, 1997]. Most patients showed scissors gait due to spasticity in lower limbs, but it was not apparent in preschool children (Table II). Patients had well-integrated personalities in general. There were no difficulties in swallowing, no abnormalities of cranial nerves, and no evidence of neuropathy. There were no cerebellar signs such as nystagmus and broad-based gait, but the patients manifested clumsy and tremulous hand movements. In the upper limbs, brisk tendon reflexes were found in a majority of patients but no spasticity or contractures. Deterioration of walking and progressive contractures of lower limbs were seen in three adult patients (Patient 4, 8, and 10). It is not clear if contractures were part of the syndrome or resulted from long-standing spasticity of the limbs.

Several studies have previously described patients with similar symptoms as the family presented here [Adler, 1961; Gustavson et al., 1969, 1989; Fisher and Russman, 1974; Bundey and Griffiths, 1977; Mitchell and Bundey, 1997]. Some of these cases were sporadic [Fisher and Russman, 1974; Gustavson et al., 1969], but most of them exhibited clear autosomal recessive inheritance [Adler, 1961; Bundey and Griffiths, 1977; Gustavson et al., 1989; Mitchell and Bundey, 1997]. The clinical spectrum was quite diverse even within the same family; microcephaly, mental retardation, and epilepsy were variable features. Interestingly, although severity of disease varied among different individuals, microcephaly and mental retardation were invariably present in all of our patients.

McHale et al. [1999] have used homozygosity mapping to identify a genetic locus responsible for spastic CP in eight consanguineous families from Mirpur region of Pakistan. The affected children in this study exhibited symmetrical, nonprogressive spasticity, and no adverse perinatal history or known alternative underlying diagnosis. Three families showed a linkage to 2q24–25 [McHale et al., 1999]. One of these families (Family 8) had symptoms similar to those of our patients but they were diagnosed as having early onset hereditary spastic paraplegia [Mitchell and Bundey, 1997]. In the other two families, microcephaly was a variable feature. One family that does not map to 2q24–25 (Family 6) shares the most symptoms to the family described here. Their symptoms were more severe in that all four limbs were spastic, but microcephaly and mental retardation were also present in both patients [Mitchell and Bundey, 1997; McHale et al., 1999].

We have performed a genomewide linkage screen of the family reported here and ruled out linkage to 2q24–25 (Yoo S-Y and Walsh CA, unpublished data). We found some evidence of linkage to a distinct locus other than 2q24–25; however, we found no site in the genome where all of the patients share haplotypes, making this linkage not yet definitive. One possible explanation would be that although all 10 patients are clinically indistinguishable, the symptoms in one or two patients might have different origin, or might not be genetic.

Although genetic forms of CP tends to be rare, our report, together with the previous findings, suggests that there may be a number of recessively inherited disorders that give a rise to spastic CP-like syndrome with nonprogressive spasticity, microcephaly, and mental retardation. Identification of gene(s) involved in these disorders will provide an unique opportunity to understand the underlying mechanisms of CP.

## **ACKNOWLEDGMENTS**

We thank the patients and their families for their participation in this study; Dr. Miguel Fiol for his kind assistance in performing neurologic examination in the patients; and Dr. Annapurna Poduri and Dr. Bernard S. Chang for critical reading of the manuscript. This work was supported by a National Alliance for Autism Research (NAAR) Postdoctoral Fellowship to S.-Y.Y. and NINDS grant 2R37NS35129 to C.A.W. C.A.W. is an Investigator with the Howard Hughes Medical Institute.

### REFERENCES

Adler E. 1961. Familial cerebral palsy. J Chronic Dis 13:207–214.
 Al-Rajeh S, Bademosi O, Awada A, Ismail H, Al-Shammasi S, Dawodu A. 1991. Cerebral palsy in Saudi Arabia: A case-control study of risk factors. Dev Med Child Neurol 33:1048–1052.

Blair E, Stanley FJ. 1988. Intrapartum asphyxia: A rare cause of cerebral palsy. J Pediatr 112:515–519.

Bundey S, Alam H. 1993. A five-year prospective study of the health of children in different ethnic groups, with particular reference to the effect of inbreeding. Eur J Hum Genet 1:206–219.

Bundey S, Griffiths Mi. 1977. Recurrence risks in families of children with symmetrical spasticity. Dev Med Child Neurol 19:179–191. RAJAB ET AL.

1510

- Böök Ja. 1953. A genetic and neuropsychiatric investigation of a North-Swedish population with special regard to schizophrenia and mental deficiency. II. Mental deficiency and convulsive disorders. Acta Genet Stat Med 4:345–414.
- Fisher Rl, Russman Bs. 1974. Genetic syndromes associated with cerebral palsy. Clin Orthop Relat Res 99:2–11.
- Gustavson KH, Hagberg B, Sanner G. 1969. Identical syndromes of cerebral palsy in the same family. Acta Paediatr Scand 58:330–340.
- Gustavson KH, Modrzewska K, Erikson A. 1989. Hereditary spastic diplegia with mental retardation in two young siblings. Clin Genet 36:439–441.
- Hughes I, Newton R. 1992. Genetic aspects of cerebral palsy. Dev Med Child Neurol 34:80–86.
- Mchale DP, Mitchell S, Bundey S, Moynihan L, Campbell DA, Woods CG, Lench NJ, Mueller RF, Markham AF. 1999. A gene

- for autosomal recessive symmetrical spastic cerebral palsy maps to chromosome 2q24-25. Am J Hum Genet 64:526–532.
- Mitchell S, Bundey S. 1997. Symmetry of neurological signs in Pakistani patients with probable inherited spastic cerebral palsy. Clin Genet 51:7–14.
- Ninds. 2005. Cerebral Palsy: Hope Through Research. NINDS.
- Pharoah PO, Cooke T, Rosenbloom I, Cooke RW. 1987. Trends in birth prevalence of cerebral palsy. Arch Dis Child 62:379–384.
- Sinha G, Corry P, Subesinghe D, Wild J, Levene MI. 1997. Prevalence and type of cerebral palsy in a British ethnic community: The role of consanguinity. Dev Med Child Neurol 39:259–262.
- Stanley FJ. 1994. The aetiology of cerebral palsy. Early Hum Dev 36:81–88.
- Yannet H. 1949. Infantile cerebral palsy cases with severe mental deficiency. Pediatrics 3:820–823.